
IMAGES IN CLINICAL MEDICINE



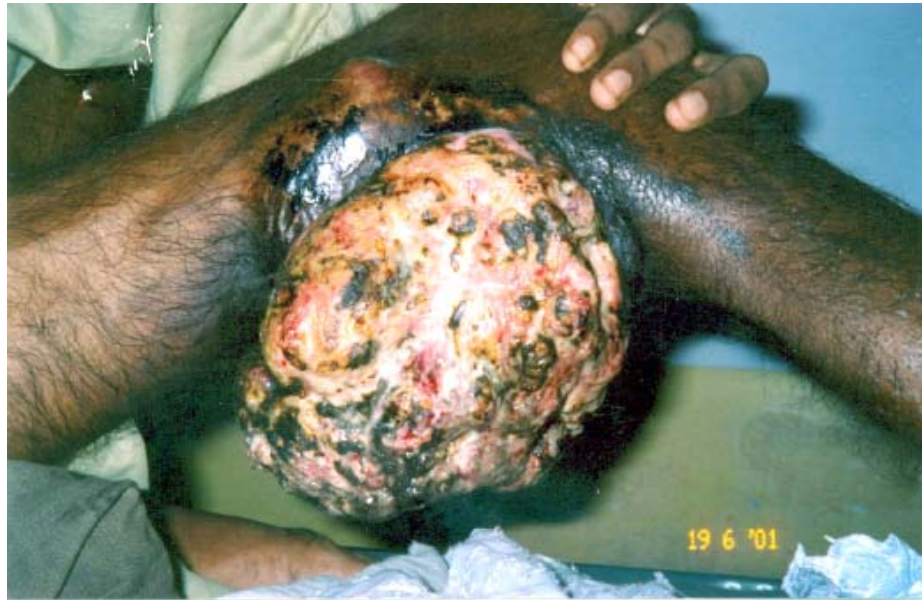

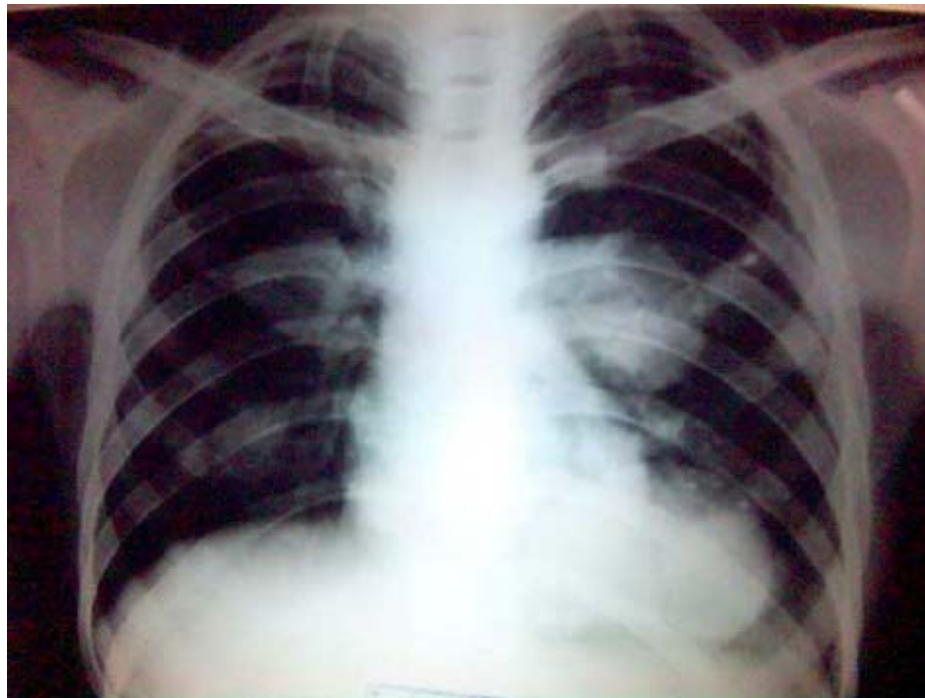

CANNON BALLS ON CHEST X-RAY

This patient with huge growth on the lateral aspect of right thigh, secondarily infected osteosarcoma, has typical cannon balls on chest x-ray, suggestive of metastases of the same to the lungs.

Salim Khattak
Assoc. Prof. Surgery
Gomal Medical College
D.I.Khan, Pakistan