
IMAGES IN CLINICAL MEDICINE



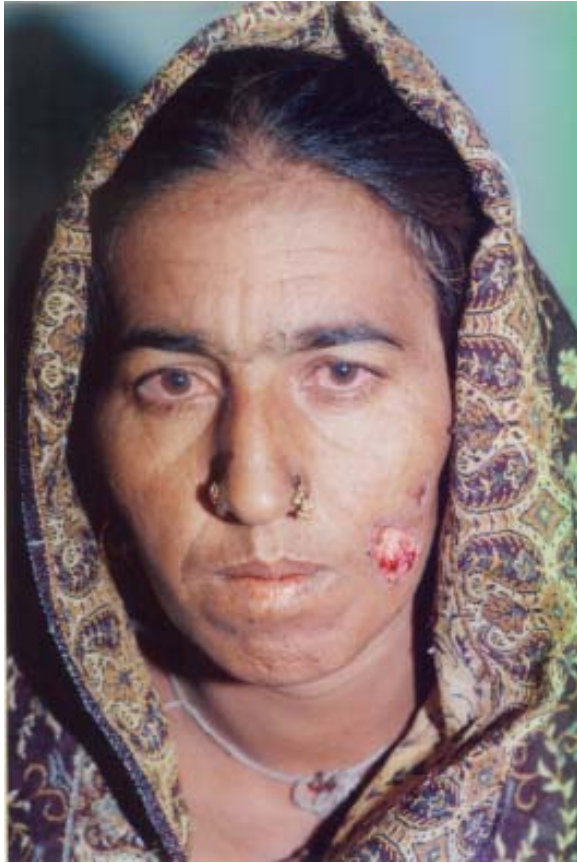

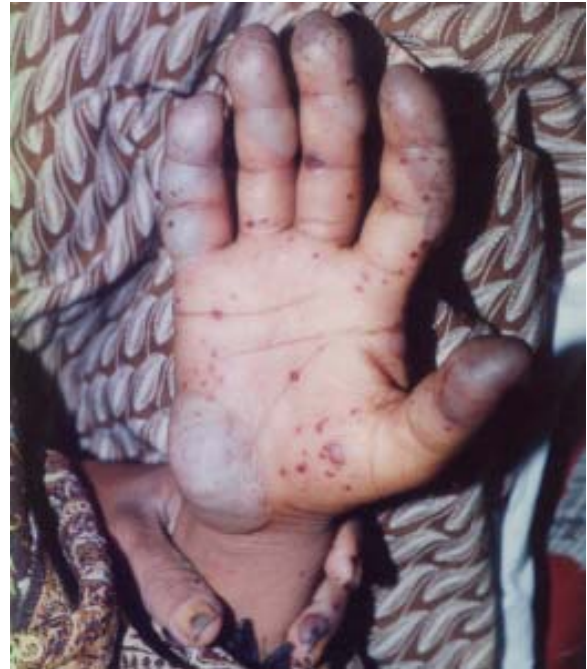

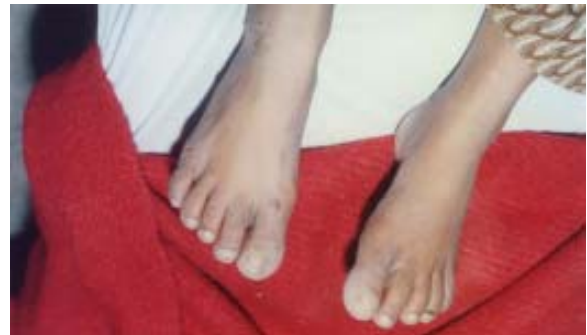

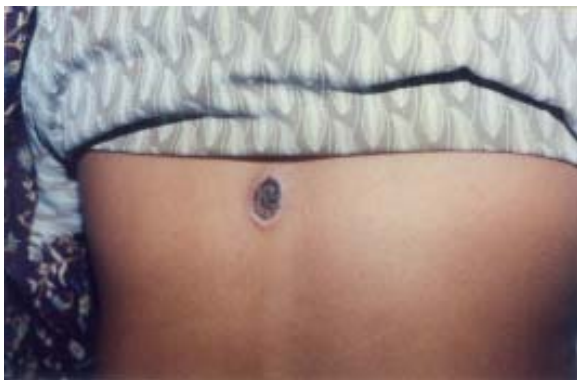

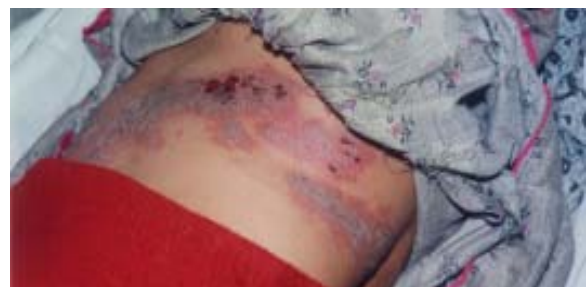

CUTANEOUS VASCULITIS

Pictures show a patient with cutaneous vasculitis. Vasculitides constitute a group of inflammatory disorders involving the walls of blood vessels of skin and viscera. Clinical presentation, investigations and management depend upon the size of blood vessels involved. Association of HCV and HIV should always be considered in a patient with vasculitis.

Sheikh Muhammad Nazir

Dermatologist
DHQ Teaching Hospital
D.I. Khan, Pakistan